



IMAGES IN PAEDIATRICS

Double meatus. Anything beyond?**Doble meato ¿Esconde algo más?**

Paula Salcedo Arroyo*, Yurema González Ruiz, Javier Pisón Chacón, Reyes Delgado Alvira

Servicio de Cirugía Pediátrica, Sección de Urología Pediátrica, Hospital Universitario Miguel Servet, Zaragoza, Spain

Received 18 September 2021; accepted 6 October 2021

We present the case of a boy aged 5 years referred to the paediatric urology clinic for assessment of a double urethral meatus, which was asymptomatic: there was no passage or dribbling of urine through the dorsal meatus. Two meatuses were observed in the physical examination, one in the normal anatomical location and in a dorsal location (Fig. 1). The voiding cystourethrogram confirmed complete urethral duplication with a normal urethra and an accessory urethra originating from the main prostatic urethra at the level of the verumontanum (Fig. 2), corresponding to type 2 coronal complete urethral duplication in the classification of Lima et al.¹ The patient underwent surgical intervention with circumcision, dissection and excision of the dorsal duplicated urethra, measuring 5 cm in length, with ligation of the base (Fig. 3). An 8 Fr urinary catheter was also inserted. The patient had a favourable outcome in the immediate postoperative period, allowing removal of the urinary catheter, and was discharged 24 h after the intervention. In the follow-up visits, it was reported that he remained asymptomatic.

Urethral duplication is a rare congenital anomaly of unknown incidence. There are different classifications. The earliest ones were proposed by Williams and Kenawi² in 1975 and by Effmann et al.³ in 1976 and, more recently, in 2016,



Figure 1 Physical examination finding double meatus: a main (apical) meatus and an accessory (dorsal) meatus.

Lima et al.¹ proposed an anatomical-functional classification. It is a clinical spectrum that ranges from the absence of symptoms to the development of infection, urinary incontinence and penile curvature.

DOI of original article:

<https://doi.org/10.1016/j.anpede.2021.10.003>

* Corresponding author.

E-mail address: paulasalcedo93@gmail.com (P. Salcedo Arroyo).

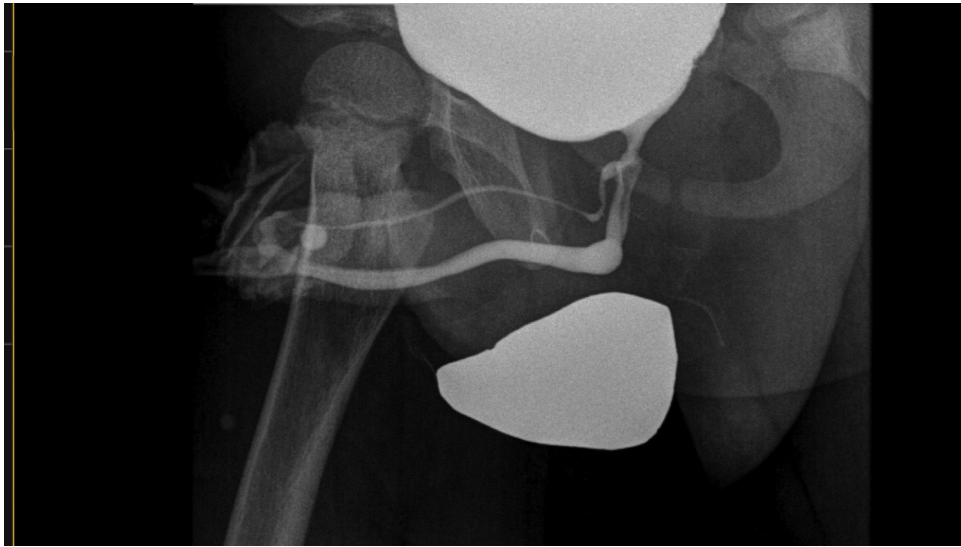

Figure 2 Voiding cystourethrogram: type 2 complete coronal urethral duplication, according to the classification of Lima et al.¹

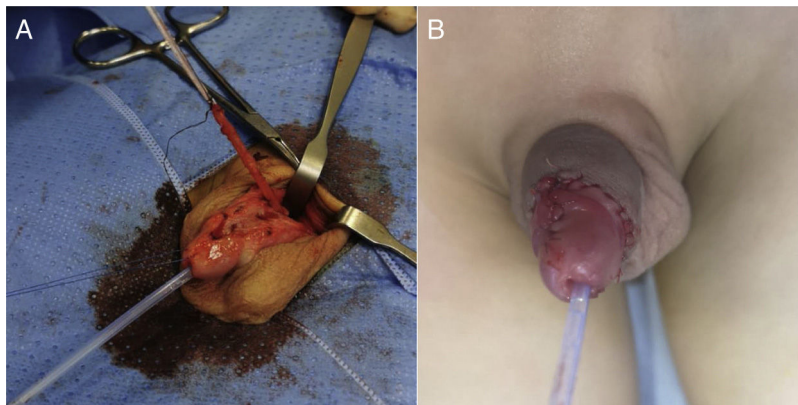

Figure 3 (A) Surgical intervention: dissection and removal of duplicated urethra. (B) Postoperative outcome.

A physical examination of the genitals and perineum is necessary to suspect the diagnosis, with visualization of a second meatus, noting its location and likely trajectory.

The anatomy of the duplicated urethra can be determined by means of imaging tests with contrast and cystourethrography, allowing differentiation of the main urethra and the accessory one and assessment of the integrity of the former for the purposes of planning the surgical management.

References

1. Lima M, Destro F, Maffi M, Persichetti Proietti D, Ruggeri G. Practical and functional classification of the double urethra: a variable, complex and fascinating malformation observed in 20 patients. *J Pediatr Urol.* 2017;13(1):42.e1–7.
2. Williams DI, Kenawi MM. Urethral duplications in the male. *Eur Urol.* 1975;1(5):209–15.
3. Effman EL, Lebowitz RL, Colodny AH. Duplication of the urethra. *Radiology.* 1976;119:179–85.