estimates obtained based on the level of creatinine highlight the need to interpret cystatin C levels with caution in the context of malignancy, both at diagnosis and during the follow-up, and the need to introduce new markers in everyday clinical practice that provide a more accurate assessment of glomerular filtration.

References

- Demirtaş S, Akan Ö, Can M, Elmali E, Akan H. Cystatin C can be affected by nonrenal factors: a preliminary study on leukemia. Clin Biochem. 2006;39:115–8, http://dx.doi.org/10.1016/j.clinbiochem.2005.10.009.
- Shimabukuro W, Hamada S, Oshiro T, Nakada S, Hyakuna N, Nakanishi K. High serum cystatin C levels in juvenile myelomonocytic leukemia patients without abnormal kidney function. Pediatr Nephrol. 2022;37:1687–91, http://dx.doi.org/10.1007/s00467-021-05418-9.
- 3. Leto G, Crescimanno M, Flandina C. On the role of cystatin C in cancer progression. Life Sci. 2018;202:152-60, http://dx.doi.org/10.1016/j.lfs.2018.04.013.
- 4. Latcha S. Serum cystatin C level can be used to estimate GFR in patients with solid tumors: CON. J Onco-Nephrology. 2022;6:115-8, http://dx.doi.org/10.1177/23993693221119216.

- Speeckaert MM, Seegmiller J, Glorieux G, Lameire N, Van Biesen W, Vanholder R, et al. Measured glomerular filtration rate: the query for a workable golden standard technique. J Pers Med. 2021;11:949, http://dx.doi.org/10.3390/jpm11100949.
- 6. Pottel H, Delanaye P, Schaeffner E, Dubourg L, Eriksen BO, Melsom T, et al. Estimating glomerular filtration rate for the full age spectrum from serum creatinine and cystatin C. Nephrol Dial Transplant. 2017;2:497–507, http://dx.doi.org/10.1093/ndt/gfw425.

Manuel Vaqueiro Graña*, Diego Morante Martínez, Alejandro Zarauza Santoveña, Juan Bravo Feito, Laura Espinosa Román

Servicio de Nefrología Infantil, Hospital Universitario La Paz, Madrid, Spain

* Corresponding author.

E-mail addresses: mvg71993@gmail.com, manuel.vaqueiro@salud.madrid.org (M. Vaqueiro Graña).

https://doi.org/10.1016/j.anpede.2023.04.014 2341-2879/

© 2023 Asociación Española de Pediatría. Published by Elsevier España, S.L.U. This is an open access article under the CC BY-NC-ND license (http://creativecommons.org/licenses/by-ncnd/4.0/).

Cutaneous and hepatic infantile haemangiomas as a clinical manifestation of Beckwith Wiedemann syndrome

Hemangiomas infantiles cutáneos y hepáticos como manifestación clínica de síndrome de Beckwith-Wiedemann

Dear Editor:

Infantile haemangiomas (IHs) are the most frequent type of benign tumours in children; however, they may be problematic, leading to complications such as ulceration, functional impairment, hypothyroidism or disfigurement, in which case propranolol is the first-line treatment. In addition, IHs, depending on the location, may be associated to other diseases such as PHACE syndrome, LUMBAR syndrome or, if there are 5 or more cutaneous lesions, liver haemangioma. Screening ultrasonography is recommended to rule the latter out.¹

We present the case of an infant aged 3 months with asymptomatic cutaneous lesions with a vascular appearance present from birth. The salient personal history included conception with assisted reproductive technology (ART), delivery by caesarean section due to suspected subclinical chorioamnionitis (week 28^{+2}), large weight and length for gestational age (at the 92th and 98th percentiles), umbilical hernia, mild macroglossia and hyaline membrane disease treated with one dose of surfactant. The family history was unremarkable. The physical examination

revealed 7 purplish-red papules with a vascular appearance, 2-6 mm in diameter, located in the right palm, penis, back, clavicle and right shoulder, compatible with multiple IHs (Fig. 1).

Due to the presence of more than 5 haemangiomas, an ultrasound examination of the abdomen was performed, revealing between 10 and 15 space-occupying lesions, hypoechogenic, oval, some with a Doppler signal within, compatible with hepatic haemangioma (Fig. 2A and B). The complete blood count, thyroid and liver function panels and the alpha-foetoprotein test did not detect any relevant abnormalities. Early treatment was initiated with oral propranolol at a dose of 1 mg/kg every 12 h for a duration of 1 year, with resolution of the hepatic haemangiomas within 4 months (Fig. 2C and D) and progressive regression of the cutaneous haemangiomas. Given the presence of macroglossia, umbilical hernia and macrosomia, the patient exhibited 1 cardinal feature and 2 suggestive features (4 points in total) for the diagnosis of Beckwith-Wiedemann syndrome (BWS). When a patient has a score of 4 points or greater, it is possible to make a clinical diagnosis of BWS without awaiting the results of genetic testing, although testing is still recommended.² Testing of the 11p15.5 locus by means of methylation-specific multiplex ligation-dependent probe amplification (MS-MLPA) evinced loss of methylation of the imprinting control region 2 (ICR2), compatible with BWS.

Beckwith-Wiedemann syndrome is the most frequent overgrowth syndrome, with a prevalence of 1 case per 10340 naturally conceived births and 1 case per 1126 births from ART.³ It is characterised by macroglossia, macrosomia, abdominal wall defects, neonatal hypoglycaemia and

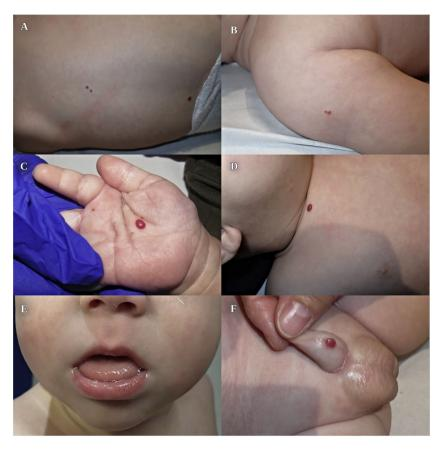

Figure 1 A-D and F) Clinical image. Red papules with a vascular appearance measuring 2–6 mm located in the back, right shoulder, right palm, right clavicle and penis. E) Clinical image. Mild macroglossia.

an increased risk of embryonal tumours.²⁻⁶ However, vascular tumours are rare in affected patients.

This syndrome is most frequently caused by genomic imprinting defects (epigenetic disorders) in chromosome region 11p15.5 in 2 critical domains: imprinting control regions 1 and 2 (ICR1 and ICR2). The most frequent causative defect (50% of cases) is loss of methylation in domain ICR2 in the maternal allele, which results in inhibition of the expression of *CDKN1C*, a cell cycle inhibitor gene. Less frequently, BWS may be secondary to uniparental disomy in the 11p15 region (20%) or gain of methylation at the maternal ICR1 allele (5%) leading to overexpression of the insulin-like growth factor 2 (*IGF2*) gene and repression of the non-translated long non-coding RNA *H19* tumour-suppressor gene. These changes give rise to the overgrowth phenotypes associated with this syndrome.^{2–4}

Infantile haemangiomas occur in approximately 4% to 5% of births, and they are the most common type of tumour in infants.¹ Their pathogenesis is not well understood, although recent studies have found increased expression of IGF2 in the proliferative phase of IH, suggesting that this protein may play a key regulator of haemangioma proliferation.⁷ The association of IH and BWS may involve the *IGF2*⁷ and *CDKN1C* genes, as both are strong regulators of foetal growth. In the case of our patient, the identified molecular defect was loss of methylation of ICR2, resulting in inhibition of the

expression of *CDKN1C* and therefore in cellular proliferation.

There are few reports in the literature of cases of association of BWS with IH. Recently, Macchiaiolo et al described one patient in whom BWS (paternal uniparental disomy) was associated with cutaneous and hepatic haemangiomas.^{2,5} Previously, Francisco et al had published a case of BWS associated with multiple IHs in the lung, liver and axilla.⁶ Isolated IHs in the spleen, liver or even the placenta have also been described in patients with SBW.² To our knowledge, this is the second instance of BWS associated with multiple cutaneous and hepatic IHs reported in the literature.

In conclusion, vascular tumours, and multiple IHs in particular, may be associated with BWS and be part of its disease spectrum, so they should be taken into account in the differential diagnosis to allow early diagnosis and treatment.

References

 Krowchuk DP, Frieden IJ, Mancini AJ, Darrow DH, Blei F, Greene AK, et al. Subcommittee on the management of infantile hemangiomas. Clinical Practice Guideline for the Management of Infantile Hemangiomas. Pediatrics. 2019;143:e20183475, http://dx.doi.org/10.1542/peds.2018-3475.

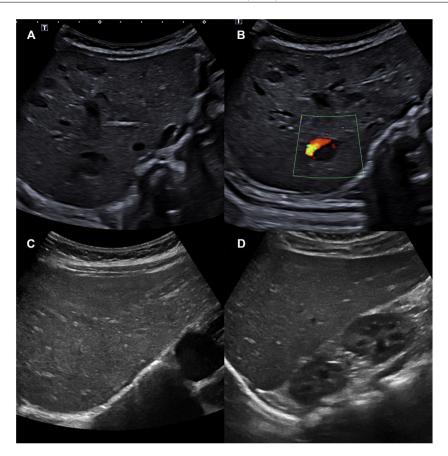

Figure 2 A and B) Abdominal ultrasound scan with visualization of 10 to 15 hypoechogenic space-occupying lesions compatible with hepatic haemangioma. A Doppler signal can be seen in image B. C and D) Abdominal ultrasound scan at 4 months of treatment, in which the hepatic haemangiomas can no longer be seen. Absence of Doppler signal.

- Brioude F, Kalish JM, Mussa A, Foster AC, Bliek J, Ferrero GB, et al. Expert consensus document: Clinical and molecular diagnosis, screening and management of Beckwith-Wiedemann syndrome: an international consensus statement. Nat Rev Endocrinol. 2018;14:229–49, http://dx.doi.org/10.1038/nrendo.2017.166.
- 3. Carli D, Operti M, Russo S, Cocchi G, Milani D, Leoni C, et al. Clinical and molecular characterization of patients affected by Beckwith-Wiedemann spectrum conceived through assisted reproduction techniques. Clin Genet. 2022;102(4):314–23, http://dx.doi.org/10.1111/cge.14193.
- Venot Q, Canaud G. Les syndromes de surcroissance segmentaire et les stratégies thérapeutiques [Segmental overgrowth syndromes and therapeutic strategies]. Med Sci (Paris). 2020;36:235-42, http://dx.doi.org/10.1051/medsci/2020023.
- Macchiaiolo M, Markowich AH, Diociaiuti A, Gonfiantini MV, Buonuomo PS, Rana I, et al. Diffuse infantile hepatic hemangiomas in a patient with Beckwith-Wiedemann syndrome: A new association? Am J Med Genet A. 2020;182:1972-6, http://dx.doi.org/10.1002/ajmg.a.61718.
- Francisco T, Gonçalves RM, Borges C, Neto MT. Multiple haemangiomas, diaphragmatic eventration and Beckwith-Wiedemann syndrome: an unusual association. BMJ Case Rep. 2013;2013, http://dx.doi.org/10.1136/bcr-2013-010077, bcr2013010077.
- Drut RM, Drut R. Extracutaneous infantile haemangioma is also Glut1 positive. J Clin Pathol. 2004;57:1197–200, http://dx.doi.org/10.1136/jcp.2003.012682.

Arantxa Muñiz de Lucas^{a,*}, Elena Naz Villalba^a, Gonzalo Manuel Botija Arcos^b, Elena Jaime Lara^c, Jose Luis López Estebaranz^a

 ^a Servicio de Dermatología, Hospital Universitario Fundación Alcorcón, Alcorcón, Madrid, Spain
^b Servicio de Pediatría, Hospital Universitario Fundación Alcorcón, Alcorcón, Madrid, Spain
^c Servicio de Genética, Hospital Universitario Fundación Alcorcón, Alcorcón, Madrid, Spain

* Corresponding author. *E-mail address*: munizdelucasarantxa@gmail.com (A. Muñiz de Lucas).

13 March 2023 17 April 2023

https://doi.org/10.1016/j.anpede.2023.08.009 2341-2879/

© 2023 Asociación Española de Pediatría. Published by Elsevier España, S.L.U. This is an open access article under the CC BY-NC-ND license (http://creativecommons.org/licenses/by-ncnd/4.0/).