## analesdepediatría

www.analesdepediatria.org

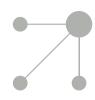

### IMAGES IN PAEDIATRICS

# Respiratory distress syndrome due to pulmonary hypoplasia and neonatal congenital lymphedema



Síndrome de distrés respiratorio por hipoplasia pulmonar y linfedema congénito neonatal

Julio César Moreno Alfonso\*, Alberto Pérez Martínez, Ada Y. Molina Caballero, Carlos Bardají Pascual

Servicio de Cirugía Pediátrica, Hospital Universitario de Navarra, Pamplona, Spain

Received 28 March 2022; accepted 9 June 2022 Available online 13 March 2023

We present the case of a male newborn aged 20 h in whom prenatal examinations had been normal and with a history of congenital oedema that had not been evaluated in first-degree relatives. At birth, he had respiratory distress that required non-invasive ventilation and swelling of the lower extremities. The physical examination revealed hard, cold oedema in both legs with thickening of the skin and ungual dysplasia (Fig. 1), in addition to hypoventilation in the base of the right lung.

A chest radiograph and computed tomography scan evinced right pulmonary hypoplasia (Fig. 2A), and a lymphoscintigraphy was requested due to suspicion of congenital lymphoedema, which confirmed the absence of lymphatic vessels in the lower extremities (Fig. 2B). The patient received a clinical diagnosis of type I congenital lymphoedema type I, or Milroy disease.

At present, at age 7 months, the patient is free of respiratory symptoms and in treatment with lower extrem-

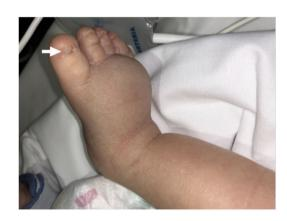

**Figure 1** Hard, cold and symmetrical oedema in legs and dorsum of feet with thickening of the dermis and ungual dysplasia (arrow).

DOI of original article: https://doi.org/10.1016/j.anpedi. response (Fig.

\* Corresponding author.

2022.06.008

E-mail addresses: juliomoreno.md@gmail.com (J.C. Moreno Alfonso), alperezma@gmail.com

(A. Pérez Martínez), adyemoca@yahoo.com (A.Y. Molina Caballero), carlos.bardaji.pascual@navarra.es (C. Bardají Pascual).

ity compression and physical therapy, with a favourable response (Fig. 3). Genetic testing is underway.

Milroy disease is a rare condition with an estimated incidence of 1 case per 6000 live births with a 1:2.3 male-to-female ratio. It is caused by a variant in the *VEGFR3* gene encoding the vascular endothelial growth factor receptor 3, resulting in aplasia or dysplasia of lymphatic vessels. It manifests as congenital progressive oedema in the lower

2341-2879/© 2022 Asociación Española de Pediatría. Published by Elsevier España, S.L.U. This is an open access article under the CC BY-NC-ND license (http://creativecommons.org/licenses/by-nc-nd/4.0/).

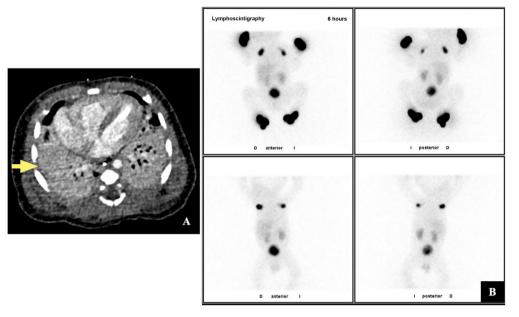

Figure 2 (A) Computed tomography evincing bilateral partial pulmonary hypoplasia, more marked on the right side (arrow). (B) Lymphoscintigraphy with visualization of axillary lymph nodes but not of popliteal and inguinal nodes, compatible with congenital lymphatic aplasia.

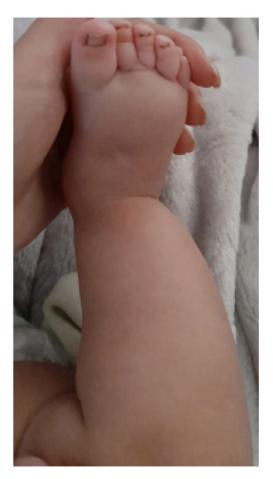

**Figure 3** Progressive reduction of lymphoedema after 6 months of compression and physical therapy.

extremities, in isolation or as part of a syndrome.<sup>2</sup> Although it is infrequent and it is still unclear what it is associated with, the presence of congenital lymphoedema must prompt an investigation of the family history and a lymphatic and genetic evaluation.<sup>3</sup> Appropriate multidisciplinary treatment may prevent progression to functional limitations, complications and sequelae. In selected cases refractory to conservative treatment, surgical treatment with vascularized lymph node transfer is a possible alternative that has achieved good results in recent case series.<sup>4</sup>

### **Funding**

This research did not receive any external funding.

#### Conflicts of interest

The authors have no conflicts of interest to declare.

#### References

- Urbaneja E, Garrote R, Pino MA, González H. Linfedema congénito secundario a enfermedad de Milroy. An Pediatr (Barc). 2017;86(3):169-70, http://dx.doi.org/10.1016/j.anpedi.2015.12.007.
- De Godoy AC, De Godoy LM, De Godoy JM, De Fatima M. Clinical aspects of congenital primary lymphedema. J Pediatr Rehabil Med. 2021;14(1):51–3, http://dx.doi.org/10.3233/PRM-190642.
- Cheirif O, Ramírez L, Toussaint S, Lammoglia L. Enfermedad de Milroy o linfedema primario congénito asociado a carcinoma espinocelular invasor. Actas Dermosifiliogr. 2016;107(10):864-6, http://dx.doi.org/10.1016/j.ad.2016.05.011.
- 4. Bolletta A, Di Taranto G, Chen SH, Elia R, Amorosi V, Chan JC, et al. Surgical treatment of Milroy disease. J Surg Oncol. 2020;121(1):175-81, http://dx.doi.org/10.1002/jso.25583.