



SCIENTIFIC LETTER

Airway management in the neonate with Moebius syndrome[☆]



Manejo de la vía aérea en el neonato con síndrome de Moebius

Dear Editor:

Moebius syndrome (MS) is characterised by non-progressing congenital facial palsy and impaired ocular abduction due to involvement of the VII (facial) and VI (abducens) cranial nerves, respectively. Its prevalence is estimated at 1 in 125 000 live births, with no difference between the sexes.¹ The aetiology of MS is unknown; the disorder has been associated with genetic and environmental factors, such as foetal ischaemia and the use of drugs such as misoprostol during early pregnancy.² Although it is widely known as MS, from the perspective of dysmorphology it would be more correctly termed as a sequence, as an initial change during embryonal development would result in a cascade of secondary events.

Moebius syndrome can be diagnosed early in the neonatal period. Its characteristic features are deficient sucking due to incomplete closure of the lips, the absence of a facial expression, incomplete closure of the eyelids during sleep, drooling and esotropia.¹

Abnormalities in swallowing and breathing are frequent in newborns with this disease. Approximately 90% of these patients had craniofacial anomalies that predispose the newborn to airway obstruction.³

We made a retrospective review of the cases of 7 newborns (5 male) with MS managed at the department of otorhinolaryngology in the 2006–2018 period, analysing the clinical manifestations, the findings of endoscopy and the video fluoroscopic swallow study and the treatment received (Table 1).

All the patients had strabismus and bilateral facial palsy (Fig. 1). Three patients (42.9%) had a history of maternal use of a drug use to induce abortion (misoprostol) in the first trimester of pregnancy. Three patients presented associated malformations: Poland syndrome in 1 (hypoplasia of the major pectoralis muscle) and Pierre-Robin sequence in 2 (retrognathia, cleft palate and glossoptosis).

The examination detected micrognathia, palate anomalies and glossoptosis in 6 patients (85.7%) and retrognathia in 3 (42.9%). The 3 patients that experienced severe

respiratory distress underwent intubation with a Holinger anterior commissure laryngoscope by an ear, nose and throat (ENT) specialist with specific training in complex airway management in children, followed by performance of tracheotomy.

The video fluoroscopic swallow study revealed laryngeal penetration in all patients and lower airway aspiration in 3 (42.9%). All 7 patients underwent placement of a nasogastric tube in the first days of life. All received treatment for reflux and early swallowing rehabilitation.

Other findings included involvement of other cranial nerves ($n=4$), hypotonia ($n=6$), club foot ($n=7$), heart disease ($n=2$), chest and outer ear malformations ($n=4$).

The mean duration of follow-up was 6 years. Two patients still need tracheostomy and gastrostomy tubes and have language delay, autism and self-harming behaviours (P1 and P3). Another patient (P2) underwent decannulation at age 3 years, and at present can consume foods of any consistency by mouth and exhibits adequate cognitive functioning, as do the remaining patients.

The clinical picture of MS is heterogeneous. Its differential diagnosis must include various diseases that can cause facial paralysis: neonatal trauma (use of forceps), hereditary congenital facial paresis, myotonic dystrophy, infectious diseases (otitis, herpes zoster), various cancers or Guillain-Barré syndrome, among others.

As was the case in other published case series, we found a strong association between attempted termination of pregnancy with misoprostol and the subsequent birth of an individual with MS.²

Early rehabilitation of swallowing is essential. The combination of motor rehabilitation and dietary modification allow improvement in swallowing. In most cases, eating skills improve as the child grows. Gastrostomy is indicated in cases where safe and effective oral feeding cannot be achieved.

Retromicrognathia can cause posterior displacement of the tongue toward the pharynx (glossoptosis), obstructing the airway. Most patients respond to positional therapy, although extreme cases may require tracheotomy. At present, jaw distraction is the first-line treatment for this condition, as it prevents the need for tracheotomy and other, less effective procedures such as glossopexy.

Many children with MS require multiple surgeries, for instance, facial reconstructive surgery and/or surgical correction of strabismus. There is a high risk associated with the use of anaesthesia.⁴

Limited mouth opening, retromicrognathia, glossoptosis and cleft palate are frequent features in patients with MS that have been associated with failed or difficult intubation.

[☆] Please cite this article as: Cuestas G, Quiroga V, Zanetta A, Giménez E. Manejo de la vía aérea en el neonato con síndrome de Moebius. An Pediatr (Barc). 2019;91:264–267.

Table 1 Clinical manifestations, craniofacial anomalies, findings of endoscopic examination and video fluoroscopy swallow study, and treatment of patients with MS.

	P1	P2	P3	P4	P5	P6	P7
<i>Respiratory symptoms associated with dysphagia^a</i>							
Inspiratory stridor	Yes	Yes	Yes	Yes	Yes	No	Yes
Sleep apnoea	Yes	Yes	Yes	No	No	No	No
Respiratory distress	Severe	Severe	Severe	Mild	No	Mild	No
Impaired sucking	Yes	Yes	Yes	Yes	Yes	Yes	Yes
Choking and coughing on oral feeding	Yes	Yes	Yes	Yes	No	No	Yes
Drooling	Yes	Yes	Yes	Yes	Yes	Yes	Yes
<i>Craniofacial abnormalities</i>							
Micrognathia	Yes	Yes	Yes	Yes	Yes	Yes	No
Retrognathia	Yes	Yes	Yes	No	No	No	No
Palate anomaly	Cleft palate	High-arched palate	Cleft palate	Submucous cleft palate	High-arched palate	Cleft palate	No
<i>Endoscopic findings^b</i>							
Glossoptosis	Severe	Severe	Severe	Moderate	Mild	Mild	No
Larynx	GER signs	GER signs	LM GER signs	GER signs	LM	Normal	LM
Pharynx	Pharyngeal pooling	Pharyngeal pooling	Pharyngeal pooling	Small pharynx	Normal	Normal	Normal
<i>Findings of video fluoroscopic swallow study^c</i>							
Nasal pharyngeal reflux	Yes	Yes	Yes	Yes	Yes	Yes	Yes
Impaired posterior containment	Yes	Yes	Yes	Yes	Yes	Yes	Yes
Residues	Yes	Yes	Yes	Yes	Yes	Yes	Yes
Penetration	Yes	Yes	Yes	Yes	Yes	Yes	Yes
Aspiration	Yes	Yes	Yes	No	No	No	No
Gastro-oesophageal reflux	Yes	Yes	Yes	Yes	Yes	Yes	Yes
<i>Treatment</i>							
Tracheotomy	Yes	Yes	Yes	No	No	No	No
Pureed food	No	No	No	Yes	Yes	Yes	Yes
Gastrostomy	Yes	Yes	Yes	No	No	No	No
Nissen fundoplication	Yes	No	Yes	No	No	No	No

LM, laryngomalacia; MS, Moebius syndrome; P, patient.

GER signs: indirect signs of gastro-oesophageal reflux (arytenoid swelling and redness, congestion of the mucosa of the posterior pharyngeal wall).

^a Involvement of IX cranial nerve in P2 and P4, IX, X and XII cranial nerves in P1 and IX, X, XII and VIII cranial nerves in P3.

^b Vocal cord movement was normal in all patients.

^c Impaired posterior containment (bolus in hypopharynx more than 2s after start of pharyngeal phase), presence of residues (in pyriform sinuses, vallecula and pharyngeal walls), penetration (entry of bolus contents to laryngeal vestibule) and aspiration (passage of bolus contents to lower airway).



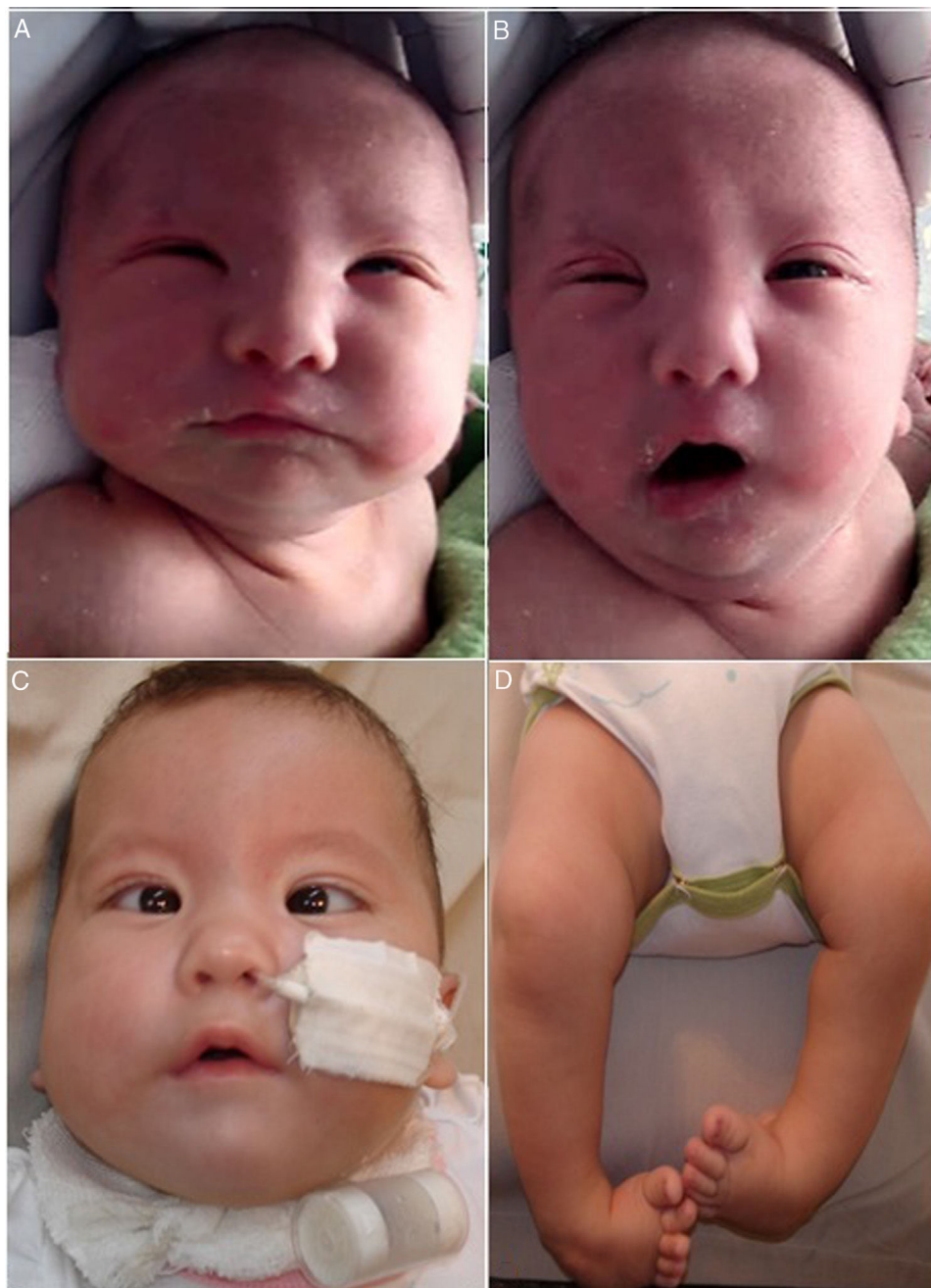

Figure 1 Newborn with bilateral facial palsy at rest (A) and during crying (B): (A) incomplete closure of eyelids (lagophthalmos). (B) Evident facial asymmetry during crying. “Mask face” with partial conservation of function of right inferior facial musculature (deviation of homolateral corner of the mouth). (C) Same patient featured in A and B at age 3 months with nasogastric and a tracheostomy tubes. Evidence of esotropia and low position of the ears. (D) Bilateral clubfoot.

In this patients, spontaneous ventilation should be considered with avoidance of muscle relaxants. Face masks with Guedel airways may be useful. Laryngeal mask airways and flexible bronchoscopy are alternative methods that should be available to patients.⁴⁻⁶

The management of children with MS requires a multidisciplinary team. Early rehabilitation is essential to optimise the recovery of the different impaired functions and improve outcomes and quality of life in these patients.

References

1. Picciolini O, Porro M, Cattaneo E, Castelletti S, Masera G, Mosca F, et al. Moebius syndrome: clinical features, diagnosis, management and early intervention. *Ital J Pediatr.* 2016;42:56.
2. Jotz GP, Schwarz K. The etiology of Möbius syndrome: a social problem? *Int Arch Otorhinolaryngol.* 2014;18:227-8.
3. Hobaika AB, Neves BS, Fernandes ML, Guedes VC. Anesthesia in a patient with moebius sequence: case report. *Rev Bras Anesthesiol.* 2009;59:341-3.

- Arpaci H, Kadioglu M, Tuzuner-Oncul A. Anesthetic management of a case with Moebius syndrome. *Int J Exp Dent Sci.* 2012;1:37–9.
- Budić I, Šurdilović D, Slavković A, Marjanović V, Stević M, Simić D. Moebius syndrome: challenges of airway management. *Acta Clin Croat.* 2016;55 Suppl. 1:594–7.
- Poveda R. Secuencia de Moebius en anestesiología. *Rev Chil Anest.* 2012;41:140–3.

Giselle Cuestas^{a,*}, Víctor Quiroga^b, Adrián Zanetta^b,
Eliana Giménez^b

^a Sección de Endoscopia Respiratoria, División de Otorrinolaringología, Hospital General de Niños «Dr. Pedro de Elizalde», Buenos Aires, Argentina

^b Servicio de Otorrinolaringología, Hospital Interzonal Especializado Materno Infantil «Don Victorio Tetamanti», Mar del Plata, Buenos Aires, Argentina

* Corresponding author.

E-mail address: giselle.cuestas@yahoo.com.ar (G. Cuestas). 2341-2879/

© 2019 Published by Elsevier España, S.L.U. on behalf of Asociación Española de Pediatría. This is an open access article under the CC BY-NC-ND license (<http://creativecommons.org/licenses/by-nc-nd/4.0/>).

Surveillance of multiresistance: Vancomycin-resistant *Enterococcus* spp.[☆]



Vigilancia de multirresistentes: *Enterococcus* spp. resistente a vancomicina

Dear Editor:

Multidrug-resistant bacteria are a significant public health problem due to the limited treatment alternatives, their capacity for epidemic spread from colonized individuals and the possibility of horizontal transmission, including the emergence of outbreaks. In 2007, the Sociedad Española de Microbiología Clínica y Enfermedades Infecciosas (Spanish Society of Clinical Microbiology and Infectious Diseases) published a document on surveillance culture of multidrug-resistant organisms relevant in nosocomial infections, which was updated in 2015.^{1,2} Each hospital establishes strategies for the active detection of colonization by multidrug-resistant bacteria adapted to local epidemiological characteristics, although a general protocol for this purpose has also been published.³ Given the low prevalence of vancomycin-resistant enterococcus (VRE) species in Spain and the fact that no strains with this phenotype had been isolated in our hospital, VRE was excluded from our initial surveillance protocol. Data from the European Antimicrobial Resistance Surveillance Network (EARS-Net) from 2014 showed a proportion of 7.9% (95% CI, 6–11%) of vancomycin resistance in invasive strains of *Enterococcus faecium*, with a significant increase between 2011 and 2014. In Spain, the proportion was of 2.4% (95% CI, 1–4%), without significant changes in the 2011–2014 period.⁴ These data refer to *Enterococcus faecium* because in this species resistance to glycopeptides is compounded by a high level of resistance to β -lactam agents (infrequent in *Enterococcus faecalis*), which restricts the treatment alternatives even further. The

aim of our study was to describe the corrective modification of our protocol following the isolation of the first strains of VRE. These strains were detected by rectal swab culture in a chromogenic medium (Brilliance™ VRE Agar, Oxoid) with confirmation of their identity and antimicrobial susceptibility testing by broth microdilution (Vitek®2 Compact, bioMérieux) and the E-test (E-test®, Oxoid). We submitted the VRE isolates involved in infection or suspected contagion to the Instituto de Salud Carlos III (ISCIII) for genotyping and investigation of molecular epidemiology. Between 2007 and June 2018, there were 109 cases of bacteraemia due to *Enterococcus* spp. in 102 patients at the Hospital Infantil Niño Jesús of Madrid. Two *E. faecium* isolates (2017) were resistant to vancomycin (*vanA* phenotype). These isolates were obtained 9 days apart from immunosuppressed patients hospitalised in the same room. The minimum inhibitory concentrations (MICs) of teicoplanin in these patients were 32 and 64 mg/L, and the MICs of daptomycin were 2 and 4 mg/L, while the MIC for vancomycin was greater than 256 mg/L for both patients. The genetic profiles of the isolates were identical. The active search of VRE through June 2018 resulted in detection of 8 cases of colonization (in 7 cancer patients and 1 patient with hydrocephalus staying in the PICU). Three of the cases of VRE colonization were detected 8, 16 and 17 days after the identification of the first case of bacteraemia due to VRE in cancer patients hospitalised in the same room as the patients with bacteraemia due to VRE. One isolate corresponded to a strain that was genetically related to the isolates in patients with bacteraemia, and the genetic profile of another colonization isolate was probably also related to the bacteraemia isolates. After the inclusion of VRE in our active surveillance protocol, we found a rate of colonization by VRE of 1% (April 2017–June 2018). There have been no additional outbreaks or cases of colonization since February 2018. The magnitude of the multiple drug resistance phenomenon has compelled major health care facilities to invest in the containment of these organisms through the early detection of carriage status.⁵ In line with this, in 2014 the microbiology laboratory of our hospital introduced routine surveillance of the microorganisms with the highest clinical and epidemiological impact (methicillin-resistant *Staphylococcus aureus* and extended-spectrum β -lactamase- or carbapenemase-producing Enterobacteriaceae)³ in patients likely to have

[☆] Please cite this article as: González-Abad MJ, Alonso Sanz M. Vigilancia de multirresistentes: *Enterococcus* spp. resistente a vancomicina. *An Pediatr (Barc).* 2019;91:267–268.