analesdepediatría

www.analesdepediatria.org

SPECIAL ARTICLE

Implication in Paediatrics of the First International Consensus Statement for the Diagnosis and management of pseudohypoparathyroidism and related disorders^{*}



Gabriel Ángel Martos-Moreno^{a,b,c,*}, Beatriz Lecumberri^{d,e,f}, Guiomar Pérez de Nanclares^g

^a Servicio de Endocrinología, Hospital Infantil Universitario Niño Jesús; Instituto de Investigación Sanitaria Hospital La Princesa (IIS La Princesa), Madrid, Spain

^b Departamento de Pediatría, Universidad Autónoma de Madrid (UAM), Madrid, Spain

^c CIBERobn, ISCIII, Madrid, Spain

^d Departamento de Endocrinología y Nutrición, Hospital Universitario La Paz, Madrid, Spain

^e Departamento de Medicina, Universidad Autónoma de Madrid (UAM), Madrid, Spain

^f Grupo de Investigación en Enfermedades Endocrinas, Instituto de Investigación Sanitaria Hospital La Paz (IdiPaZ), Madrid, Spain ^g Grupo de Investigación de Enfermedades Raras, Laboratorio de (Epi)Genética Molecular, Instituto de Investigación Sanitaria BioAraba, OSI Araba-Txagorritxu, Vitoria-Gasteiz, Spain

Received 20 November 2018; accepted 22 November 2018 Available online 23 January 2019

KEYWORDS

Pseudohypoparathyroidism; PHP; Albright hereditary osteodystrophy; AHO; Acrodysostosis; *GNAS* **Abstract** Since Albright and co-workers described pseudohypoparathyroidism in 1942 as the combined presence of hypocalcaemia and hyperphosphataemia associated with the existence of tissue resistance to parathyroid hormone (PTH) action upon normal renal function, great advances have been made in the clinical and genetic profile of patients affected by this condition. Furthermore, not only have genetic bases of pseudohypoparathyroidism been unravelled, but also variants in other genes involved in the PTH/PTHrP signalling pathway through $Gs\alpha$, have been identified as the cause of diseases that share clinical features with pseudohypoparathyroidism.

In the paediatric setting, the first symptoms suggesting the impairment of this signalling pathway are the presence of subcutaneous ossifications, brachydactyly and/or early onset obesity, followed by the possible development of PTH resistance. This clinical suspicion should be confirmed by an accurate molecular diagnosis to allow for coordinated multidisciplinary clinical

* Corresponding author.

2341-2879/© 2018 Asociación Española de Pediatría. Published by Elsevier España, S.L.U. This is an open access article under the CC BY-NC-ND license (http://creativecommons.org/licenses/by-nc-nd/4.0/).

^{*} Please cite this article as: Martos-Moreno GÁ, Lecumberri B, Pérez de Nanclares G. Implicaciones en pediatría del primer consenso internacional para el diagnóstico y asistencia a pacientes con pseudohipoparatiroidismo y enfermedades relacionadas. An Pediatr (Barc). 2019;90:125.e1-125.e12.

E-mail addresses: gabrielangel.martos@salud.madrid.org, gabrielangelmartos@yahoo.es (G.Á. Martos-Moreno).

PALABRAS CLAVE

Pseudohipoparatiroidismo; PHP; Osteodistrofia hereditaria de Albright; OHA; Acrodisostosis; GNAS management. Among the features of this group of disorders, physicians should pay attention to evaluation of PTH and/or thyrotropin (TSH) resistance at diagnosis and throughout follow-up, as well as growth hormone deficiency, hypogonadism, skeletal deformities, dental impairment, obesity, insulin resistance, impaired glucose tolerance or type 2 diabetes mellitus and hypertension, as well as ectopic ossifications (either subcutaneous or affecting deeper tissues) and impairment of neurocognitive development.

© 2018 Asociación Española de Pediatría. Published by Elsevier España, S.L.U. This is an open access article under the CC BY-NC-ND license (http://creativecommons.org/licenses/by-nc-nd/ 4.0/).

Implicaciones en pediatría del primer consenso internacional para el diagnóstico y asistencia a pacientes con pseudohipoparatiroidismo y enfermedades relacionadas

Resumen Desde que en 1942 Albright y colaboradores describieran por primera vez el pseudohipoparatiroidismo como la existencia de hipocalcemia e hiperfosfatemia asociadas a resistencia tisular a la hormona paratiroidea (PTH) en presencia de una función renal normal, se han realizado grandes avances en la caracterización clínica y genética de los pacientes afectos de esta enfermedad. De hecho, no solo se han identificado las alteraciones moleculares responsables, sino que se ha podido establecer que variantes en otros genes de la misma vía de señalización, PTH/PTHrP a través de la proteína Gs α , son la causa de enfermedades que comparten determinadas manifestaciones clínicas con el pseudohipoparatiroidismo.

En el ámbito pediátrico, los primeros síntomas o signos que deben hacernos pensar en alteraciones en esta vía son la presencia de osificaciones subcutáneas, la braquidactilia y/o la obesidad de inicio precoz, seguidas en el tiempo por la posible aparición de resistencia a la PTH. Esta sospecha clínica deberá ser confirmada mediante un diagnóstico molecular que permita el correcto seguimiento clínico coordinado y multidisciplinar. Entre los aspectos a tener en cuenta en la atención de estos pacientes se incluye la evaluación al diagnóstico y seguimiento de la eventual presencia de resistencia a la PTH y a la hormona tirotropa (TSH), deficiencia de hormona de crecimiento (GH), hipogonadismo, alteraciones esqueléticas, alteraciones de la salud dental, obesidad, resistencia a la acción de la insulina, intolerancia a la glucosa o diabetes mellitus tipo 2 e hipertensión, así como osificaciones ectópicas (subcutáneas o con afectación de tejidos más profundos) y alteración del desarrollo neurocognitivo.

© 2018 Asociación Española de Pediatría. Publicado por Elsevier España, S.L.U. Este es un artículo Open Access bajo la licencia CC BY-NC-ND (http://creativecommons.org/licenses/by-nc-nd/4.0/).

Introduction

Pseudohypoparathyroidism (PHP) encompasses a group of diseases characterized by physical manifestations that usually include, with variable frequency, skeletal shortening, usually acromelic, short stature, early-onset obesity and ectopic ossifications in association with endocrine abnormalities that may include resistance parathyroid hormone (PTH) and thyroid stimulating hormone (TSH). These diseases are caused by genetic and/or epigenetic changes in the PTH/PTHrP signalling pathway involving the Gs α protein.¹

This document is an abridged version of the first international consensus statement on the diagnosis and management of pseudohypoparathyroidism and related disease, recently published in the journal *Nature Reviews Endocrinology*,² presenting the most relevant considerations and recommendations for the paediatric age group. We ought to highlight the participation of representatives of patient associations in the development of this consensus statement, including the one in Spain (asociacionpaciente-sphp@gmail.com).

Clinical diagnosis

Pseudohypoparathyroidism and related diseases comprehend a wide clinical spectrum. Some of its manifestations, such as ossifications, brachydactyly or hypocalcaemia, are frequently overlooked in very young children and eventually noticed as time goes by.

Case definitions

The term ''Albright's hereditary osteodystrophy'' (AHO) is used to refer to a constellation of clinical manifestations first described by F. Albright that include a round face, a pyknic body type with short stature, brachydactyly (which may have late onset) and ectopic ossifications.³ Cognitive delay was subsequently added as another characteristic feature (although it is mainly found in patients with PHP1A); furthermore, obesity, especially with early onset, and macrocephaly relative to stature can also be part of the phenotype of AHO.⁴⁻⁶

Pseudohypoparathyroidism type Ia (PHP1A) was initially defined as the association of resistance to multiple hormones, including PTH and TSH, an AHO phenotype and reduced Gs α activity in in vitro assays.⁷ Resistance to TSH is usually detected early, in some cases during neonatal screening, while resistance to PTH tends to develop later on.^{8,9} Similarly, brachydactyly develops progressively, usually becoming evident before puberty.¹⁰ Other characteristics have since been described in patients with PHP1A (decreased neonatal length, early-onset obesity, cognitive disturbances). Thus, it is possible that patients with very early-onset obesity or with neonatal hypothyroidism actually have PHP1A but have not yet developed the classical clinical and chemical profile of the disease (resistance to PTH and/or brachydactyly), which may result in delayed diagnosis.²

Pseudohypoparathyroidism type Ic (*PHP1C*) has been defined as the association of all the features of PHP1A but with evidence of normal $Gs\alpha$ activity in in vitro complementation assays.¹¹ Due to the overlap with PHP1A and the lack of assessment of $Gs\alpha$ activity in most published reports—and therefore the lack of differentiation between PHP1A and PHP1C—both the consensus statement and the summary we provide here do not specifically differentiate PHP1C, but instead treat it as a variant of PHP1A, both in the text and in the recommendations, unless otherwise specified.

Pseudohypoparathyroidism type lb (*PHP1B*) was initially described as isolated resistance to PTH in the absence of the AHO phenotype and with normal levels of Gs α activity. Some patients with PHP1B have biochemical characteristics and some features of the AHO phenotype that overlap with PHP1A (which makes distinguishing these two diseases difficult).^{12,13}

Pseudo-*PHP* (PPHP) is defined as presence of the AHO phenotype with reduced levels of Gs_{α} activity in the absence of resistance to PTH.¹⁴ These patients often present with subcutaneous ossifications (*osteoma cutis* and bony plaques),¹⁵ and in some cases there is mild resistance to PTH and TSH.¹⁶

Progressive osseous heteroplasia (POH) consists in the presence of ectopic ossifications extending deeply into connective tissue. Patients with POH usually exhibit no other signs of AHO and normal sensitivity to PTH. The ossifications can cause severe ankylosis in the affected joints and local growth retardation.¹⁷

Acrodysostosis is defined as the association of severe brachydactyly, facial dysostosis and hypoplasia of the nasal root. The brachydactyly usually involves the phalanges, metacarpals and metatarsals excepting the thumbs and halluces. Radiographic examination reveals conical and accelerated bone maturation, and these changes may be present from birth or soon after.¹⁸

Pseudohypoparathyroidism type II is characterized by an increase in the levels of cAMP in response to the infusion of exogenous PTH, but with a deficient phosphaturic response.¹⁹ The molecular cause of this variant is still unknown.

Main clinical features of pseudohypoparathyroidism and related diseases

The diagnosis of these diseases in the paediatric age group may be challenging, as many of their manifestations are nonspecific. The differential diagnosis of patients with obesity, early-onset hypothyroidism (possibly congenital), short stature and/or brachydactyly is very broad and includes multiple endocrine diseases and syndromes (Table 1).²

In most patients with PHP, the most prominent clinical manifestations are *symptoms of hypocalcaemia secondary to resistance to PTH*²⁰ (usually with onset in late childhood).²¹ Periods of rapid growth (which entail an increase in calcium requirements) or nutritional calcium or vitamin D deficiency can trigger or exacerbate these symptoms.²²

The first biochemical abnormalities observed in these patients are usually elevation of serum PTH and phosphate levels followed by hypocalcaemia (with low levels of calcium in urine and normal or low levels of calcitriol), with a gradual onset that lasts months or even years.^{23,24}

Prolonged secondary hyperparathyroidism manifesting with chronic hypocalcaemia and 1,25-dihydroxyvitamin D deficiency has been associated with the development of tertiary hyperparathyroidism in adult patients with PHP1B²⁵ (although it may also develop in adolescents) and can cause bone resorption and demineralization similar to those observed in rickets.

Resistance to PTH is also found in patients with acrodysostosis secondary to mutations in the *PRKAR1A* gene, although the presence of hypocalcaemia has not been documented in this group. Patients with mutations in the *PDE4D* gene usually have normal levels of PTH.²⁶

Ectopic ossification may occur in diseases caused by changes in the GNAS gene, such as PHP1A/1C, PPHP and POH. Ectopic ossification is not the same as calcification and is not related to serum levels of calcium or phosphorus. It may manifest in the form of plagues (osteoma cutis) at birth or in the early years of life, or as isolated nodules in older children. There may be multiple nodules, and the nodules are hard on palpation and of variable size.^{27,28} There is no evidence that ossifications in these patients are the result of local traumatic injury. Ectopic ossifications are found in 100% of patients with POH, 80-100% of patients with PPHP/AHO, 30-60% of patients with PHP1A and in exceptional cases of PHP1B.²³ To date, there are no reports of ossifications in patients with acrodysostosis. In patients with POH, ossifications develop gradually and extend into the muscles, tendons and ligaments. They may be limited or be more prominent in one side of the body.¹⁷

Brachydactyly in PHP and related diseases can be classified as type E, which is defined as a variable shortening of the metacarpals (especially the 5th, 4th and 3rd metacarpals), usually combined with normal length of phalanges and occasionally by relative shortening of the metatarsals. Brachydactyly develops over time and may not be present in the early stages of life, ^{10,29} except in patients with acrodysostosis, ¹⁸ and its frequency and severity vary between the different diseases in this group (with the highest prevalence being 100% in patients with acrodysostosis). In any case, brachydactyly is not specific to PHP and related

 Table 1
 Differential diagnosis of pseudohypoparathyroidism (PHP) and related diseases based on the main presenting feature.

Main feature	Differential diagnosis	Associated signs and comments
Hypocalcaemia with elevated PTH	Vitamin D deficiency or resistance	Improvement with vitamin D therapy. Rickets, alopecia.
	Hypophosphatemic rickets	Enlargement of metaphyses.
		Genu valgum.
		Elevated alkaline phosphatase and
		hypophosphataemia.
	Hypoparathyroidism due to mutations in the	Use different assays to confirm elevation of
	PTH gene	serum PTH levels.
Brachydactyly	Trichorhinophalangeal syndrome due to mutations in the <i>TRPS1</i> gene	Dysmorphism: slowly growing and sparse hair, laterally sparse eyebrows, bulbous nose, long and flat philtrum, thin upper lip
		and protruding ears.
		Hip dysplasia, small feet and shortening of first metatarsal, exostosis and ivory
	lastated bus should be done a France sint of	epiphyses.
	Isolated brachydactyly type E associated with mutations in the <i>HOXD13</i> gene	Syndactyly, lengthening of distal phalanges with shortening of the hallux.
		Hypoplasia/aplasia, lateral phalangeal
		duplication and/or clinodactyly.
	Brachydactyly mental retardation syndrome	Obesity, short stature.
	due to microdeletions in the 2q37 locus	Brachydactyly.
		Cognitive impairment and abnormalities of psychomotor development.
	Turner syndrome (partial or complete	Short stature, low birth weight, gonadal
	absence of one of the X chromosomes)	dysgenesis with ovarian failure, variable neurocognitive impairment.
		Brachydactyly and Madelung deformity.
	Brachydactyly type E with short stature due to mutations in the <i>PTHLH</i> gene	Short stature of variable severity, altered breast development. Oligodontia and delayed tooth eruption,
		malposition of teeth.
Subcutaneous	Acponyulapric	Pseudoepiphysis. Brachydactyly
ossifications	Acne vulgaris Skin tumours such as pilomatrixomas,	
Sincations	chondroid syringomas, basal cell	
	carcinoma, pilar cysts and naevi	
	Secondary or traumatic osteoma cutis and	
	miliary osteoma	
	Inflammatory conditions, such as scars,	
	chronic venous insufficiency, morphea,	
	scleroderma, dermatomyositis or myositis	
Progressive	ossificans progressiva Fibrodysplasia ossificans progressiva due to	Progressive ossification of skeletal muscles,
ossifications	a recurrent activating missense mutation of	tendons, fascia and ligaments.
	ACVR1	Upper dorsal region and neck are regions
		affected first, trauma alters the natural
		course of disease.
	Tumoural coloinasis due to 50522 -	Congenital malformation of the great toes.
	Tumoural calcinosis due to FGF23 or	Deposition of calcium within the skin or
	GALNT3 mutations	muscles. Hyperphosphataemia.
Early-onset obesity	Beckwith-Wiedemann syndrome	Hemihypertrophy. Macroglossia.
,	Genetic, cytogenetic or syndromic	
	anomalies associated to early-onset obesity,	
	such as Prader-Willi syndrome	
	Monogenic causes of obesity (leptin-POMC	
	signalling pathway, genes involved in nituitary axis development)	
	pituitary axis development)	

Table 1 (Continued)		
Main feature	Differential diagnosis	Associated signs and comments
Early-onset hypothyroidism	Congenital hypothyroidism of any aetiology	Orthotopic, small-sized thyroid. Moderate TSH elevation.
	Resistance to TSH due to TSH receptor mutations	
Arterial hypertension	Autosomal dominant hypertension and brachydactyly type E syndrome	Short stature.

PHP, pseudohypoparathyroidism; POMC, proopiomelanocortin; PTH, parathyroid hormone; TSH, thyroid-stimulating hormone. This list of differential diagnoses is far from exhaustive, but considers the main diseases with presentations overlapping PHP and related diseases.

disorders and can be found in patients with many other disorders³⁰ (Table 1).

Patients with PHP1A frequently (if not always) exhibit elevated serum levels of TSH and normal or mildly decreased levels of thyroid hormones. Some patients present with clinically significant hypothyroidism. The elevation of TSH due to resistance to this hormone may be present since birth and detected during neonatal screens. In PHP1B, TSH levels are in the upper limit of normal or mildly elevated in 30% to 100% of patients.^{2,23,31} Resistance to TSH may be found in patients with acrodysostosis due to PRKAR1A mutations, but not in patients with PDE4D mutations.^{26,32} A large subset of patients with PHP1A and PHP1B have elevated levels of calcitonin, while resistance to gonadotropins seems to be considerably milder compared to resistance to other hormones (such as TSH or PTH), which has led to the hypothesis that patients with PHP1A have only partial resistance to gonadotropins.²

There are other signs that, on account of not causing measurable hormone changes, may not be recognized as manifestations of the spectrum of PHP and related diseases. In fact, while these early symptoms may already be apparent in early childhood, the diagnosis is often delayed until puberty in patients with PHP1A or acrodysostosis, and even to adulthood in patients with PHP1B, unless the patient has a positive family history. The presence of ossifications may lead to earlier diagnosis in cases of POH or osteoma cutis. Among these changes, we ought to highlight anthropometric abnormalities in newborns and obesity. The presence of small anthropometric values for gestational age has been described in patients with mutations in the paternal GNAS allele³³ and in most patients with acrodysostosis and mutations in the PRKAR1A or PDE4D genes.^{26,32} Most of these patients have short stature as adults (the mean final height z-score in patients with PPHP or AHO is of less than -2.0), while patients with methylation changes in the GNAS locus exhibit moderately increased birth weights and lengths, and, while the data on their adult height is scarce, they suggest that the final height is within the normal range.³⁴

Although it is also a nonspecific feature, the development of *obesity* is associated with PHP-related diseases, such as PHP1A/1C or acrodysostosis. We ought to note that obesity in these patients is more pronounced in childhood compared to adulthood. Patients with PHP1A may also exhibit a progressive reduction in insulin sensitivity.^{5,35,36} We recommend that clinicians be particularly mindful of these manifestations, since accurate diagnosis can have extremely important implications in management, as it allows: (a) early screening and treatment of associated endocrine complications, such as TSH or PTH resistance; (b) prevention and treatment of obesity or short stature; (c) adequate treatment of ectopic ossifications and (d) adequate genetic and prenatal counselling.

Evolution of the classification of pseudohypoparathyroidism and related diseases

The current classification distinguishes variants of PHP such as PHP1A, PHP1B, PHP1C and PPHP. As we mentioned above, classical subtype assignment is based on the presence of the AHO phenotype and the characterization of hormone resistance patterns and $Gs\alpha$ protein activity through in vitro assays. However, this scheme excludes diseases like acrodysostosis or POH, whose clinical phenotypes may overlap. This overlap poses a challenge to diagnosis and renders the current classification scheme obsolete. Furthermore, the tools available for assessment have evolved, the technique to measure $Gs\alpha$ activity in cell membranes is not widely available, and molecular diagnosis has become the gold standard for differentiation of PHP variants. While a new classification scheme has been proposed for this set of diseases,¹ it remains to be validated.

Molecular diagnosis

Fig. 1 presents a sequential algorithm with the recommendations for the molecular assessment and diagnosis of PHP and related diseases.

In case of clinical suspicion of PHP, it is recommended that the molecular diagnosis include DNA sequence, methylation and copy number variant analyses at the *GNAS* locus.²

In the paediatric age group, patients are most frequently diagnosed after displaying some of the characteristics of the AHO phenotype (mainly short stature and/or early-onset obesity), so the molecular evaluation should start with the sequencing of the *GNAS* gene.²¹ A similar approach should be applied to the investigation of patients with ectopic ossifications.² If the causative variant has been identified, it is important to determine whether it is located in the

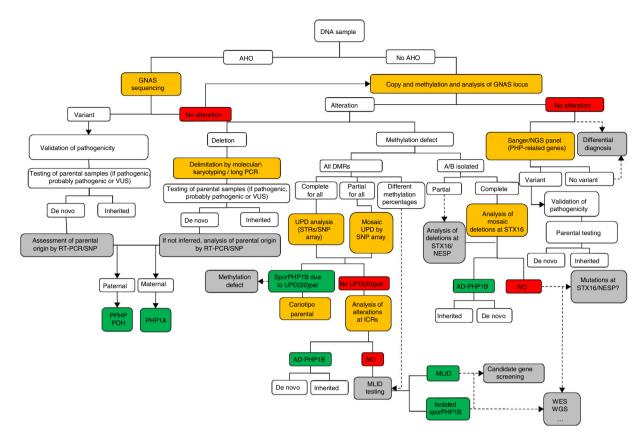

Figure 1 Molecular algorithm for the confirmation of diagnosis of PHP and related disorders.

If the patient presents with Albright hereditary osteodystrophy (AHO), genetic alterations at GNAS should be assessed, including point mutations (sequencing) and genomic rearrangements. Once the variant is found, its pathogenicity should be confirmed according to guidelines⁴⁰, and, when possible, the parental origin should be determined.

In the absence of AHO, the investigation should start with the assessment of epigenetic alterations. Based on the results of the investigation of the methylation status, further tests will be performed to reach the final diagnosis: (a) if the methylation defect is restricted to GNAS A/B:TSS-DMR, *STX16* deletions should be screened for, and, if present, the diagnosis of autosomal dominant-pseudohypoparathyroidism type 1B (AD-PHP1B) is confirmed; (b) if methylation is abnormal at the four DMRs, paternal uniparental disomy of chromosome 20 (UPD(20q)pat) should be screened for; (c) in the absence of UPD(20q)pat, deletions at *NESP/AS* should be screened for; (d) if no genetic cause is identified as the cause of the methylation defect, the sporadic form of the disease (sporPHP1B) is suspected.

After exclusion of the GNAS locus as the cause of the phenotype, and in patients with AHO, pseudohypoparathyroidism (PHP)-related genes should be sequenced (that is, at least PDE4D and PRKAR1A).

Squares in yellow indicate the technology; in green, the final molecular confirmation; and in grey, suggested future steps or research. ICRs, imprinting control regions; MLID, multi-locus imprinting disturbance; NGS, next-generation sequencing; POH, progressive osseous heteroplasia; RT-PCR, reverse-transcription PCR; SNP, single-nucleotide polymorphism; STRs, short tandem repeats (microsatellites); UPD, uniparental disomy; VUS, variant of uncertain significance; WES, whole exome sequencing; WGS, whole genome sequencing.

paternal or the maternal allele in order to plan the appropriate followup. This can be done by genetic testing of the parents or, in case of de novo mutations, by RT-PCR or SNP analysis.

In the absence of manifestations of AHO, patients are usually evaluated to assess the symptoms of hypocalcaemia,²¹ and the molecular evaluation should start with the determination of the level of methylation at the *GNAS* locus. When changes in methylation are detected, the underlying genetic causes should be investigated (deletions in *STX16*, *NESP/AS* or uniparental disomy) for the purpose of providing adequate genetic counselling.

In cases of severe brachydactyly involving every bone in the hand and with onset in the early years of life, it is important to rule out acrodysostosis by sequencing the *PRKAR1A* and *PDE4D* genes.²⁶

Treatment and followup

At presence, there is no evidence from prospective clinical trials focused on the management and followup of patients with PHP and related diseases. The recommendations given in Table 2 are the result of a review of the literature published until the consensus process and the expert opinion

	Birth to age 2 years	Early childhood, 2–6 years	Late childhood-adolescence
Anticipatory guidance			
Family counselling	•	•	•
Genetic counselling	At diagnosis	At diagnosis	At diagnosis
Medical evaluation			
Linear growth	•	•	•
Weight gain/BMI	•	•	•
Descent of testes	•	•	If not assessed before
Blood pressure	N/A	* •	•
Development/cognition	•	•	S
Psychosocial evaluation	N/A	•	S
Ectopic ossifications		•	•
Orthodontic/dental	N/A	•	•
Bone age study	N/A	 (in case of growth deceleration) 	 (in case of growth deceleration)
Calcium and phosphate homeostasis	•	•	•
Thyroid	•	•	•
Puberty	N/A	N/A	(biochemistry tests if delayed puberty)
GH/IGF axis	N/A	•	•
Carbohydrate and lipid metabolism	N/A	•	•
Fertility	N/A	N/A	S

Table 2 Summary of the main interventions to perform in paediatrics practice for the followup of patients with pseudohypoparathyroidism and related diseases.

• At diagnosis and subsequently once a year; N/A, not applicable; S, subjective (based on medical history and physical examination). * At least once a year with a sphygmomanometer cuff of appropriate size.

of its participants. Although a comprehensive review of the recommendations for treatment and followup can be found in Table 3, we will devote a few paragraphs to summarize the most important aspects of the management of paediatric patients.

Resistance to parathyroid hormone

In many cases, resistance to PTH is identified when the patient develops manifestations of hypocalcaemia.²⁰ This chronic hypocalcaemia, in association with hypophosphataemia, can result in the intracranial deposition of calcium and the deposition of calcium and phosphorus in the eyes, which may lead to the development of cataracts or macular degeneration.³⁷

The approach to the treatment in patients with chronic hypocalcaemia must be more aggressive compared to other types of hypoparathyroidism, including administration of active vitamin D (calcitriol) or analogues (alfacalcidol), as well as oral calcium supplements as needed to normalize serum calcium levels. It is important to maintain serum levels of PTH in the upper range of normal, avoiding both suppression of PTH (which would result in hypercalciuria and the development of nephrocalcinosis) and the development of hyperparathyroidism (which would have an adverse effect on bone mineralization or on growth plates).²

Management of growth and growth hormone deficiency

A considerable percentage of patients with PHP and associated diseases have short stature in adulthood. Thus, the mean final height of patients with PHP1A and PPHP is about 149 cm in women and 155 cm in men (2.5 SDs below the general population).³⁸ In patients with acrodysostosis the deviation from the general population is even more pronounced (z, -3.5).²⁶

Short stature develops over time. Small cohort studies in patients with PHP1A have found that growth velocity slows down a few years after birth, with a decreased pubertal growth spurt, early growth cessation and accelerated bone maturation (bone age 2 SDs greater than chronological age), which, combined with dysostosis (especially in patients with acrodysostosis) further complicates the prediction of future growth.³⁹

Patients in whom PHP is associated with growth hormone (GH) deficiency and/or patients with a history of intrauterine growth restriction that do not exhibit adequate catch-up growth could benefit from treatment with recombinant human GH (rhGH). However, we need further data on outcomes of treatment with rhGH in patients with these characteristics and also on the potential usefulness of this treatment in patients without GH deficiency.²

Table 3 Recommendations for the management and followup of patients with pseudohypoparathyroidism and related diseases.

Treatment and care

3.1. The diagnosis and management of patients with PHP and related diseases should be performed by a multidisciplinary team of specialists.

Management of resistance to PTH

3.2. At diagnosis or before starting treatment, we recommend monitoring of serum levels of PTH, calcium, phosphorus and 25-hydroxyvitamin D. Measurement of PTH, calcium and phosphorus should be performed regularly (every 6 months in children and at least yearly in adults) with the exception of patients carrying either a *GNAS* mutation on the paternal allele or a *PDE4D* mutation in whom (apart from at diagnosis) routine assessment is not necessary. Monitoring of serum levels of calcium should be more frequent in symptomatic individuals, during acute phases of growth, during acute illness and during pregnancy and breastfeeding, when dose requirements for active vitamin D metabolites or analogues might change. Levels of 25-hydroxyvitamin D should be normalized and maintained in the normal range in all patients.

3.3. Severe symptomatic hypocalcaemia requires immediate correction, which may include intravenous administration of calcium salts according to general guidelines for the management of acute hypocalcaemia in hypoparathyroidism. These patients should also receive concomitant treatment with active vitamin D metabolites (calcitriol) or analogues (alfacalcidol).

3.4. In patients with substantial and progressive increases in levels of PTH and hyperphosphataemia, treatment with active vitamin D metabolites or analogues could be considered, independently of the presence of hypocalcaemia. Calcium supplements should be considered depending on the dietary calcium intake. Serum levels of phosphorus should be monitored during treatment with vitamin D metabolites or analogues and calcium supplements.

3.4.b. Treatment with active vitamin D metabolites or analogues can also be considered when levels of PTH are more than double the upper level of normal, independently of the presence of hypocalcaemia.

3.5. The objectives of conventional management of PTH resistance include maintenance of serum calcium and phosphorus levels within the normal range while avoiding hypercalciuria (corrected for age and size) and lowering PTH levels as permitted by serum and urinary levels of calcium. We recommend the use of the active vitamin D metabolite calcitriol or the active vitamin D analogue (alfacalcidol) with or without calcium supplementation as the mainstay of treatment of chronic hypocalcaemia. Patients should not be treated with PTH or PTH analogues. During treatment, levels of PTH, calcium and phosphorus should be monitored every 6 months in asymptomatic patients and more frequently when clinically indicated. Patients and/or their families should be educated about the signs and symptoms of hypocalcaemia and hypercalcaemia.

3.6. We recommend the use of appropriate imaging tests to assess for the presence of nephrocalcinosis during the transition to adulthood.

3.7. We recommend age-appropriate imaging tests to monitor the development or worsening of nephrocalcinosis in patients with persistent hypercalciuria on repeated measurements and as clinically indicated.

3.8. A brain CT scan is indicated for the evaluation of long-term consequences of hypocalcaemia and hyperphosphataemia only when neurological manifestations are present. An ophthalmological examination is recommended to diagnose or exclude cataracts.

3.9. Phosphate binders (other than calcium) are rarely, if ever, indicated in the management of severe and long-term persistent hyperphosphataemia.

3.10. We recommend regular dental checkups every 6-12 months during childhood and as clinically indicated in adults.

Management of resistance to TSH

3.11. Evaluation of thyroid function (including autoantibodies in adolescents and adults) for early detection of TSH resistance and early intervention is recommended in all patients with PHP and related disorders at diagnosis. Thereafter, TSH monitoring is recommended every 6 months in patients aged <5 years and yearly in older children and adults.</p>
3.12. The indication or indications to treat hypothyroidism, the dosage of levothyroxine and the therapeutic goals should be the same as for any patient with hypothyroidism or subclinical hypothyroidism.

Management of growth disturbances and GH deficiency

3.13. We recommend careful monitoring of height in children at every checkup (at least every 6 months) until final height is reached.

3.14. We recommend monitoring of skeletal maturation using plain radiography in all children (with the exception of those with PHP1B) and evaluation for GH deficiency in all children exhibiting linear growth deceleration. As most patients develop GH deficiency due to GHRH resistance, clinical and/or biochemical evaluation of the GH-insulin-like growth factor 1 (IGF1) axis should be performed in all patients, typically around the age of 3–6 years and subsequently repeated as needed. 3.15. Patients with GH deficiency should be treated with rhGH. Data are needed on the outcomes of GH treatment in children who are not GH-deficient before recommending this treatment in these patients as well.

Table 3 (Continued)

3.16. Treatment with rhGH may be considered in adults with GH deficiency; however, specific evidence of the benefits of rhGH in this population is lacking, and treatment should be given according to country-specific regulations.
3.17. Patients with PHP who were born SGA and do not exhibit appropriate catch-up growth might be eligible for treatment with rhGH; however, caution should be exercised in patients with ectopic ossifications, as no data are available on the possible effect of rhGH treatment on the outcome of ossifications.

Alterations of gonadal function

3.18. Tanner staging of sexual maturation should be performed at regular intervals to monitor pubertal progression in all patients with PHP or related disorders.

3.19. Testicular descent and location should be assessed in males with PHP or related disorders. Cryptorchidism, when present, should be corrected and managed according to the standard recommendations.

3.20. We do not recommend routine biochemical assessment of the gonadal status unless clinically indicated. Hypogonadism, when present, should be treated with sex hormones following the same standard criteria, dosage and followup as in any other form of hypogonadism.

3.21. After puberty, menstrual history should be collected at each follow-up visit, and a biochemical evaluation should be requested in the presence of oligomenorrhoea or amenorrhoea in women and of hypogonadal symptoms in men.

3.22. In case of infertility, assisted reproductive treatment can be considered in adherence to national guidelines. 3.23. In patients with PHP and related disorders, natural and induced pregnancies should be monitored from an obstetrical point of view in the same way as any other pregnancy. However, dosages of active forms of vitamin D and levothyroxine might have to be adjusted. The possibility of vaginal delivery might be limited as a result of reduced pelvic size and decreased range of motion of the hips due to local ossifications.

3.24. Management of hypocalcaemia and hypothyroidism should follow the current guidelines for the management of hypoparathyroidism and hypothyroidism during pregnancy. The levels of TSH, calcium and phosphorus should be measured in the newborn. Breastfeeding is not contraindicated, but close followup and clinical monitoring of the infant (particularly of weight) is recommended.

3.25. Patients with PHP and related disorders have several potential risk factors for osteoporosis (hypogonadism, chronic elevation of PTH and GH deficiency). However, owing to the lack of evidence of increased fracture risk, routine performance of dual-energy X-ray absorptiometry (DXA) measurements is not indicated in patients with PHP and related disorders. If osteoporosis is diagnosed, management should take into account, whenever possible, treatment of the underlying secondary cause of bone loss (hypogonadism, postmenopausal status or cause related to sustained elevation of PTH levels and GH deficiency).

Management of other hormone resistances

3.26. We do not recommend routine calcitonin measurement or screening for additional hormone resistances in patients with PHP and related disorders.

Obesity and other metabolic issues

3.27. We recommend regular monitoring of BMI and eating behaviour. Educational programmes, as well as psychological support, should be provided to patients and families when obesity and/or eating disorders are present and even in the presence of a normal BMI as a preventive strategy, as these patients are at high risk. Nutritional counselling should take into account that these patients have a decreased resting energy expenditure.

3.28. We recommend that all patients with PHP and related disorders be evaluated for symptoms such as restless sleep, snoring, inattentiveness and daytime somnolence, with performance of polysomnography if symptoms are present. 3.29. Lipid and glucose metabolism should be monitored on a regular basis.

3.30. Blood pressure should be monitored regularly with an appropriately sized cuff. Patients with hypertension should be treated as clinically indicated.

Management of ectopic ossifications

3.31. The presence of cutaneous bony plaques should be investigated by careful examination at each visit in all patients with *GNAS* mutations, especially those with mutations on the paternal allele (POH and PPHP). Patients and families should be instructed about self-examination. We recommend documenting the following at each visit: location and size of ossifications; involvement of joints and impairment of movement and bone growth; predominance of lesions in areas exposed to increased pressure due to weight bearing (feet and ankles); assessment of triggering events (trauma, infection, inflammation and surgery); association with pubertal development; and treatment with rhGH.

3.32. Regular imaging of ectopic ossifications is not indicated.

3.33. Imaging of ossifications should be performed using CT or MRI, depending on localization, when the lesions are painful, symptomatic, jeopardize joint or organ function or are being considered for surgical excision.

Table 3 (Continued)

3.34. When the diagnosis of ectopic ossifications is doubtful and when fibrodysplasia ossificans progressiva has been excluded, there is no contraindication to perform a biopsy of the lesion, as no evidence suggests that inflammation or trauma leads to progression of ectopic ossifications in PHP and related disorders.

3.35. Physical therapy and meticulous skin care are the most important strategies for the prevention of development and/or progression of ectopic ossifications. Surgical excision should be considered in the presence of delimited, superficial lesions associated with pain and/or functional impairment. The patient should be referred to a surgeon with experience in the management of ectopic ossifications. In extensive ossifications around a joint, avoid immobilization (through casts), as this might lead to ankylosis of the joint.

3.36. There is no evidence for recommending the use of nonsteroidal anti-inflammatory drugs, bisphosphonates or steroids in the primary or peri-surgical treatment of asymptomatic ectopic ossifications.

Brachydactyly and orthopaedic issues

3.37. In addition to their use for diagnosis and characterization of brachydactyly, further specific radiological investigations should be reserved for patients with specific clinical suspicion of orthopaedic malformation or functional impairment, particularly in the presence of neurological signs or symptoms. Patients with severe brachydactyly should undergo a formal evaluation of their fine motor skills and be supplied with appropriate orthopaedic devices when indicated (that is, special shoes and orthopaedic insoles).

3.38. Specific multidisciplinary evaluation and therapy should be offered for rare orthopaedic or neurological manifestations: spinal stenosis, bilateral slipped capital femoral epiphyses, temporomandibular joint ankyloses, precocious scoliosis, Chiari malformation type 1 and cranial synostosis.

Management of cognitive function

3.39. Consider referral to a neuropsychologist for neurocognitive and/or behavioural assessment at diagnosis or in preschool age, particularly in patients with PHP1A and acrodysostosis due to *PDE4D* mutations, and in any other case where it is appropriate (for instance, if the patient exhibits symptoms of cognitive impairment). Consider additional testing and support as needed.

Risk of malignancy

3.40. There are no data to recommend a specific screening for malignancies in PHP and related disorders.

Obesity and metabolic comorbidities

Obesity in patients with PHP1A seems to result from a combination of hyperphagia and a decreased resting energy expenditure.³⁶ As age increases (late childhood, adolescence and early youth), hyperphagia usually decreases while the energy expenditure gradually normalizes. Consequently, obesity is less pronounced in adulthood compared to childhood.

This early obesity is also observed in patients with PHP1B. In fact, they may already be born with macrosomia or exhibit significant weight gains in the first months of life.

Consequently, it is essential to closely monitor weight (and diseases associated with excess weight, such as sleep disorders, disorders of carbohydrate or lipid metabolism, hypertension) in all patients with changes in the *GNAS* locus.

Cognitive development

Cognitive development may be altered in patients with PHP1A^{6,23} and patients with acrodysostosis secondary to mutations in *PDE4D*.¹⁸ These patients usually exhibit developmental delays and learning problems associated with

low scores in the Wechsler intelligence scale, and there is evidence that patients with PHP1A develop psychiatric manifestations more frequently, possibly as a result of long-term hypocalcaemia.

In both groups of patients, performance of a neuropsychiatric evaluation should be considered at the time of diagnosis or in early childhood to assess neurocognitive development and/or behaviour.²

Conflicts of interest

The authors have no conflicts of interest to declare.

References

- Thiele S, Mantovani G, Barlier A, Boldrin V, Bordogna P, de Sanctis L, et al. From pseudohypoparathyroidism to inactivating PTH/PTHrP signalling disorder (iPPSD), a novel classification proposed by the EuroPHP network. Eur J Endocrinol. 2016;175:P1-17.
- 2. Mantovani G, Bastepe M, Monk D, de Sanctis L, Thiele S, Usardi A, et al. Diagnosis and management of pseudohypoparathy-

roidism and related disorders: First International Consensus Statement. Nat Rev Endocrinol. 2018;14:476–500.

- Albright F, Burnett CH, Smith PH, Parson W. Pseudohypoparathyroidism — an example of "Seabright-Bantam syndrome". Endocrinology. 1942;30:922–32.
- 4. Wilson LC, Trembath RC. Albright's hereditary osteodystrophy. J Med Genet. 1994;31:779–84.
- Long DN, McGuire S, Levine MA, Weinstein LS, Germain-Lee EL. Body mass index differences in pseudohypoparathyroidism type 1a versus pseudopseudohypoparathyroidism may implicate paternal imprinting of Galpha(s) in the development of human obesity. J Clin Endocrinol Metab. 2007;92:1073–9.
- Mouallem M, Shaharabany M, Weintrob N, Shalitin S, Nagelberg N, Shapira H, et al. Cognitive impairment is prevalent in pseudohypoparathyroidism type Ia, but not in pseudopseudohypoparathyroidism: possible cerebral imprinting of Gsalpha. Clin Endocrinol (Oxf). 2008;68:233–9.
- Levine MA, Downs RW, Singer M, Marx SJ, Aurbach GD, Spiegel AM. Deficient activity of guanine nucleotide regulatory protein in erythrocytes from patients with pseudohypoparathyroidism. Biochem Biophys Res Commun. 1980;94: 1319–24.
- Kayemba-Kay's S, Tripon C, Heron A, Hindmarsh P. Pseudohypoparathyroidism type 1A-subclinical hypothyroidism and rapid weight gain as early clinical signs: a clinical review of 10 cases. J Clin Res Pediatr Endocrinol. 2016;8:432–8.
- 9. Turan S, Fernandez-Rebollo E, Aydin C, Zoto T, Reyes M, Bounoutas G, et al. Postnatal establishment of allelic Gαs silencing as a plausible explanation for delayed onset of parathyroid hormone resistance owing to heterozygous Gαs disruption. J Bone Miner Res. 2014;29:749–60.
- Virágh K, Tőke J, Sallai A, Jakab Z, Rácz K, Tóth M. Gradual development of brachydactyly in pseudohypoparathyroidism. J Clin Endocrinol Metab. 2014;99:1945–6.
- 11. Thiele S, de Sanctis L, Werner R, Grötzinger J, Aydin C, Jüppner H, et al. Functional characterization of GNAS mutations found in patients with pseudohypoparathyroidism type Ic defines a new subgroup of pseudohypoparathyroidism affecting selectively $Gs\alpha$ -receptor interaction. Hum Mutat. 2011;32: 653–60.
- De Nanclares GP, Fernández-Rebollo E, Santin I, García-Cuartero B, Gaztambide S, Menéndez E, et al. Epigenetic defects of GNAS in patients with pseudohypoparathyroidism and mild features of Albright's hereditary osteodystrophy. J Clin Endocrinol Metab. 2007;92:2370–3.
- 13. Zazo C, Thiele S, Martín C, Fernandez-Rebollo E, Martinez-Indart L, Werner R, et al. Gs α activity is reduced in erythrocyte membranes of patients with pseudohypoparathyroidism due to epigenetic alterations at the GNAS locus. J Bone Miner Res. 2011;26:1864–70.
- Albright F, Forbes AP, Henneman PH. Pseudopseudohypoparathyroidism. Trans Assoc Am Physicians. 1952;65:337–50.
- Tresserra L, Tresserra F, Grases PJ, Badosa J, Tresserra M. Congenital plate-like osteoma cutis of the forehead: an atypical presentation form. J Craniomaxillofac Surg. 1998;26:102–6.
- 16. Turan S, Thiele S, Tafaj O, Brix B, Atay Z, Abali S, et al. Evidence of hormone resistance in a pseudo-pseudohypoparathyroidism patient with a novel paternal mutation in GNAS. Bone. 2015;71:53–7.
- Pignolo RJ, Ramaswamy G, Fong JT, Shore EM, Kaplan FS. Progressive osseous heteroplasia: diagnosis, treatment, and prognosis. Appl Clin Genet. 2015;8:37–48.
- Silve C, Le-Stunff C, Motte E, Gunes Y, Linglart A, Clauser E. Acrodysostosis syndromes. Bonekey Rep. 2012;1:225.
- Drezner M, Neelon FA, Lebovitz HE. Pseudohypoparathyroidism type II: a possible defect in the reception of the cyclic AMP signal. N Engl J Med. 1973;289:1056–60.

- 20. Shoback DM, Bilezikian JP, Costa AG, Dempster D, Dralle H, Khan AA, et al. Presentation of hypoparathyroidism: etiologies and clinical features. J Clin Endocrinol Metab. 2016;101:2300–12.
- Fernández-Rebollo E, Lecumberri B, Gaztambide S, Martinez-Indart L, Perez de Nanclares G, Castaño L, et al. Endocrine profile and phenotype-(epi)genotype correlation in Spanish patients with pseudohypoparathyroidism. J Clin Endocrinol Metab. 2013;98:E996–1006.
- Linglart A, Maupetit-Méhouas S, Silve C. GNAS-related loss-offunction disorders and the role of imprinting. Horm Res Paediatr. 2013;79:119–29.
- Mantovani G. Clinical review: pseudohypoparathyroidism: diagnosis and treatment. J Clin Endocrinol Metab. 2011;96:3020–30.
- 24. Gelfand IM, Eugster EA, DiMeglio LA. Presentation and clinical progression of pseudohypoparathyroidism with multi-hormone resistance and Albright hereditary osteodystrophy: a case series. J Pediatr. 2006;149:877–80.
- 25. Neary NM, el-Maouche D, Hopkins R, Libutti SK, Moses AM, Weinstein LS. Development and treatment of tertiary hyperparathyroidism in patients with pseudohypoparathyroidism type 1B. J Clin Endocrinol Metab. 2012;97:3025–30.
- 26. Linglart A, Fryssira H, Hiort O, Holterhus P-M, Perez de Nanclares G, Argente J, et al. PRKAR1A and PDE4D mutations cause acrodysostosis but two distinct syndromes with or without GPCR-signaling hormone resistance. J Clin Endocrinol Metab. 2012;97:E2328-38.
- 27. Martin J, Tucker M, Browning JC. Infantile osteoma cutis as a presentation of a GNAS mutation. Pediatr Dermatol. 2012;29:483-4.
- 28. Schuetz P, Mueller B, Christ-Crain M, Dick W, Haas H. Aminobisphosphonates in heterotopic ossification: first experience in five consecutive cases. Spinal Cord. 2005;43:604–10.
- 29. De Sanctis L, Vai S, Andreo MR, Romagnolo D, Silvestro L, de Sanctis C. Brachydactyly in 14 genetically characterized pseudohypoparathyroidism type la patients. J Clin Endocrinol Metab. 2004;89:1650–5.
- **30.** Pereda A, Garin I, Garcia-Barcina M, Gener B, Beristain E, Ibañez AM, et al. Brachydactyly E: isolated or as a feature of a syndrome. Orphanet J Rare Dis. 2013;8:141.
- Weinstein LS, Yu S, Warner DR, Liu J. Endocrine manifestations of stimulatory G protein alpha-subunit mutations and the role of genomic imprinting. Endocr Rev. 2001;22:675–705.
- 32. Elli FM, Bordogna P, de Sanctis L, Giachero F, Verrua E, Segni M, et al. Screening of PRKAR1A and PDE4D in a large Italian series of patients clinically diagnosed with Albright hereditary osteodystrophy and/or pseudohypoparathyroidism. J Bone Miner Res. 2016;31:1215–24.
- **33.** Liu J, Russell E, Zhang D, Kaplan FS, Pignolo RJ, Shore EM. Paternally inherited Gs_{α} mutation impairs adipogenesis and potentiates a lean phenotype in vivo. Stem Cells. 2012;30:1477–85.
- **34.** Kinoshita K, Minagawa M, Anzai M, Sato Y, Kazukawa I, Shimohashi K, et al. Characteristic height growth pattern in patients with pseudohypoparathyroidism: comparison between type 1a and type 1b. Clin Pediatr Endocrinol. 2007;16:31–6.
- Ong KK, Amin R, Dunger DB. Pseudohypoparathyroidism another monogenic obesity syndrome. Clin Endocrinol (Oxf). 2000;52:389–91.
- 36. Shoemaker AH, Lomenick JP, Saville BR, Wang W, Buchowski MS, Cone RD. Energy expenditure in obese children with pseudohypoparathyroidism type 1a. Int J Obes (Lond). 2013;37: 1147–53.
- Underbjerg L, Sikjaer T, Mosekilde L, Rejnmark L. Pseudohypoparathyroidism — epidemiology, mortality and risk of complications. Clin Endocrinol (Oxf). 2016;84:904–11.
- 38. Linglart A, Carel JC, Garabédian M, Lé T, Mallet E, Kottler ML. GNAS1 lesions in pseudohypoparathyroidism Ia and IC: genotype phenotype relationship and evidence of the maternal trans-

mission of the hormonal resistance. J Clin Endocrinol Metab. 2002;87:189-97.

- **39.** Germain-Lee EL. Short stature, obesity, and growth hormone deficiency in pseudohypoparathyroidism type 1a. Pediatr Endocrinol Rev. 2006;3 Suppl. 2:318–27.
- **40.** Richards S, Aziz N, Bale S, Bick D, Das S, Gastier-Foster J, et al. Standards and guidelines for the interpretation of sequence variants: a joint consensus recommendation of the American College of Medical Genetics and Genomics and the Association for Molecular Pathology. Genet Med. 2015;17:405–24.